



Age-related macular degeneration

Paul Mitchell, Gerald Liew, Bamini Gopinath, Tien Y Wong

Age-related macular degeneration is a leading cause of visual impairment and severe vision loss. Clinically, it is classified as early-stage (medium-sized drusen and retinal pigmentary changes) to late-stage (neovascular and atrophic). Age-related macular degeneration is a multifactorial disorder, with dysregulation in the complement, lipid, angiogenic, inflammatory, and extracellular matrix pathways implicated in its pathogenesis. More than 50 genetic susceptibility loci have been identified, of which the most important are in the *CFH* and *ARMS2* genes. The major non-genetic risk factors are smoking and low dietary intake of antioxidants (zinc and carotenoids). Progression from early-stage to late-stage disease can be slowed with high-dose zinc and antioxidant vitamin supplements. Intravitreal anti-vascular endothelial growth factor therapy (eg, ranibizumab, aflibercept, or bevacizumab) is highly effective at treating neovascular age-related macular degeneration, and has markedly decreased the prevalence of visual impairment in populations worldwide. Currently, no proven therapies for atrophic disease are available, but several agents are being investigated in clinical trials. Future progress is likely to be from improved efforts in prevention and risk-factor modification, personalised medicine targeting specific pathways, newer anti-vascular endothelial growth factor agents or other agents, and regenerative therapies.

Introduction

Age-related macular degeneration (AMD) is a disease that affects the macular region of the retina, causing progressive loss of central vision.^{1,2} Early-stage AMD includes clinical signs such as drusen and abnormalities of the retinal pigment epithelium. Late-stage AMD can be neovascular (also known as wet or exudative) or non-neovascular (known as atrophic, dry, or non-exudative). Late AMD results in loss of central visual acuity, leading to severe and permanent visual impairment and legal blindness, which has a major impact on quality of life and functional independence. By 2020, the number of people with AMD globally is expected to be around 200 million, increasing to nearly 300 million by 2040,³ thus posing a major public health problem with substantial socioeconomic implications. Although AMD remains the third leading cause of severe irreversible vision loss worldwide, legal blindness and visual impairment have decreased in incidence since the introduction of treatments targeting vascular endothelial growth factor (VEGF).^{1,2,4}

Diagnosis, classification, and symptoms

AMD was traditionally diagnosed on the basis of clinical examination or assessment of colour fundus photographs. During the past two decades, spectral-domain optical coherence tomography and fundus autofluorescence imaging have been used to detect lesions, with improved resolution. Fluorescein angiography remains a useful modality to detect choroidal neovascularisation (to confirm the presence of neovascular AMD) and its location and activity (indicated by the extent of dye leakage). Optical coherence tomography angiography has emerged as a non-invasive approach that requires no dye. This method detects the presence of choroidal vascular networks seen in choroidal neovascularisation, but does not detect leakage, and will have an increasingly important role in the future.⁵⁻⁷ Use of multimodal imaging provides complementary information about AMD.

AMD has several classification systems (table 1).⁸⁻¹² Population studies have traditionally classified AMD into early and late stages, whereas clinic-based studies and trials frequently use the Age-Related Eye Diseases Study (AREDS) severity scale¹¹ and its simplified version,¹² which was validated in a population study (figure 1).¹³ To use the AREDS simplified severity scale, one risk factor is assigned for each eye with large drusen, one risk factor is assigned for each eye with pigment abnormalities, and one risk factor is assigned if neither eye has large drusen and both eyes have medium (intermediate) drusen (appendix). More specific classifications are also available. In the Beckman classification,⁹ the presence of small (<63 µm diameter), hard drusen (or drupelets) is regarded as a sign of normal ageing rather than of AMD. Thus, early AMD is defined by the presence of medium-sized drusen (63–125 µm) or retinal pigmentary changes (hyperpigmentation or hypopigmentation) in the macular region, or both; and intermediate AMD is defined as the presence of extensive medium drusen or at least one large druse, or both.⁹ Early AMD stages according to traditional classifications include the presence of early or intermediate AMD according to the Beckman classification. Late AMD is defined by the presence of signs indicating either neovascular or atrophic AMD.⁹

Early AMD is often asymptomatic. Some patients notice mild central distortion, particularly when reading, and

Lancet 2018; 392: 1147–59

Centre for Vision Research,
Department of
Ophthalmology, Westmead
Institute for Medical Research,
University of Sydney, Australia
(Prof P Mitchell MD, G Liew PhD,
B Gopinath PhD); and Singapore
Eye Research Institute,
Singapore National Eye Centre,
Duke-National University of
Singapore, Singapore
(T Y Wong MD)

Correspondence to:
Prof Paul Mitchell, Centre for
Vision Research, Department of
Ophthalmology, Westmead
Institute for Medical Research,
Westmead Hospital, University
of Sydney, Westmead,
NSW 2145, Australia
paul.mitchell@sydney.edu.au

See Online for appendix

Search strategy and selection criteria

We systematically searched PubMed and Medline databases from Jan 1, 1980, to June 30, 2017, using the search terms “macular degeneration”, “choroidal neovascularisation”, “geographic atrophy”, “drusen”, “age-related maculopathy”, “AMD”, and “ARMD”. Relevant articles in English (or English translations) were retrieved and reviewed. Reference lists of reviews and original research articles were also searched to identify relevant studies.

Definition	
Epidemiological classification (Wisconsin grading)¹⁰	
Early AMD	Large (≥ 125 μm) drusen or retinal pseudodrusen, or pigmentary abnormalities
Late AMD	Neovascular AMD or geographic atrophy
Basic clinical classification^{8*}	
No ageing changes	No drusen and no pigment abnormalities
Normal ageing changes	Only small drusen ≤ 63 μm and no pigment abnormalities
Early AMD	Medium drusen >63 μm and ≤ 125 μm , and no pigment abnormalities
Intermediate AMD	Large drusen >125 μm or any pigment abnormalities
Late AMD	Neovascular AMD or geographic atrophy
AREDS simplified severity scale points^{12†}	
0	No large drusen (>125 μm) or pigment changes in either eye
1	Large drusen or pigment changes in one eye only
2	Large drusen and pigment changes in one eye only; or large drusen or pigment changes in both eyes; or neovascular AMD or geographic atrophy in one eye
3	Large drusen and pigment changes in one eye; and large drusen or pigment changes in the fellow eye
4	Large drusen and pigment changes in both eyes

AMD=age-related macular degeneration. AREDS=Age-Related Eye Diseases Study. *Definition is based on the worse eye. †An eye with late AMD has a score of 2.

Table 1: Definitions and classification scales for AMD

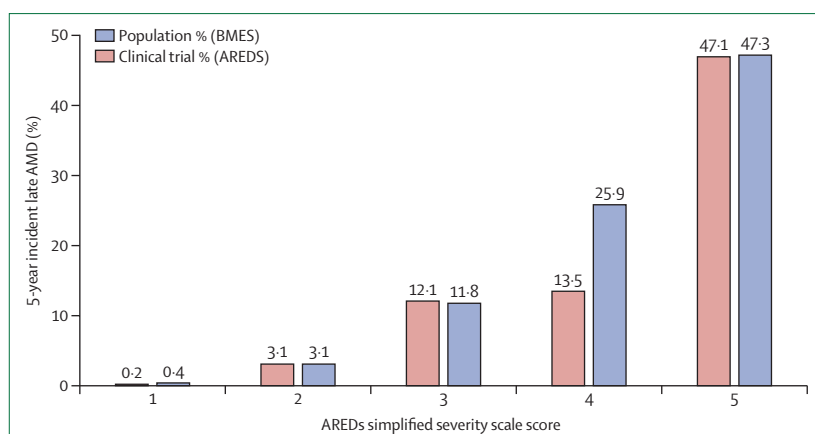

Figure 1: 5-year incidence of late AMD by AREDS simplified severity scale score in a population-based study and a clinical trial

BMES (a population-based study) and AREDS (a clinical trial) showed remarkable concordance of 5-year incidence stratified by AREDS simplified severity scale score, supporting the validity of the scale. Reproduced from Liew et al,¹³ by permission of the American Academy of Ophthalmology. AMD=age-related macular degeneration. BMES=Blue Mountains Eye Study. AREDS=Age-Related Eye Diseases Study.

reduced reading ability with low luminance. Late AMD affects central vision and can progress rapidly (in weeks or months) in the neovascular form, and more slowly (in years or decades) in the atrophic form. The earliest symptoms of AMD include distorted vision when reading, driving, or watching television, and a dark or grey patch (scotoma) in the central vision, with difficulty recognising faces. If only one eye is affected, symptoms might not be apparent until the good eye is occluded.

Neovascular AMD is characterised by the choroidal neovascularisation complex, which incorporates several typical lesions: presence of fluid or retinal haemorrhage (which can be intraretinal, subretinal, or below the retinal pigment epithelium), retinal pigment epithelial detachments, hard exudate, or subretinal fibrous scar

tissue. Multimodal imaging, particularly with optical coherence tomography, shows these manifestations clearly and provides information on the size, location, and extent of drusen, as well as the presence and activity of choroidal neovascularisation (figure 2).

Atrophic AMD is also termed geographic atrophy and includes outer retinal thinning. Geographic atrophy can be unifocal or multifocal, and can surround but spare the central macula. Geographic atrophy progresses at a rate of around 2 mm²/year on average, but this rate varies considerably.¹⁴ Multimodal imaging is especially useful to detect and monitor the progression of geographic atrophy because lesion borders and extent can be quantified with greater precision using fundus autofluorescence imaging and spectral-domain optical coherence tomography (figure 3).¹⁴ Optical coherence tomography technology continues to improve, and new algorithms could provide better anatomical endpoints for clinical trials assessing new therapies for retarding the progression of geographic atrophy.

Reticular pseudodrusen might be a risk factor for the development or progression of geographic atrophy and, to a lesser extent, neovascular AMD in the same eye.^{15,16} The nature of reticular pseudodrusen is debatable.¹⁷ This sign is best visualised on multimodal imaging, appearing as dot-like or reticular (net-like) aggregations on near-infrared imaging or colour photography, more prominently in blue light. On optical coherence tomography scans, reticular pseudodrusen appear as hyper-reflective foci in the subretinal space above the retinal pigment epithelium (hence the term pseudodrusen).

Epidemiology, prevalence, incidence, and risk factors

Three large, population-based studies—the Blue Mountains Eye Study (BMES), Beaver Dam Eye Study

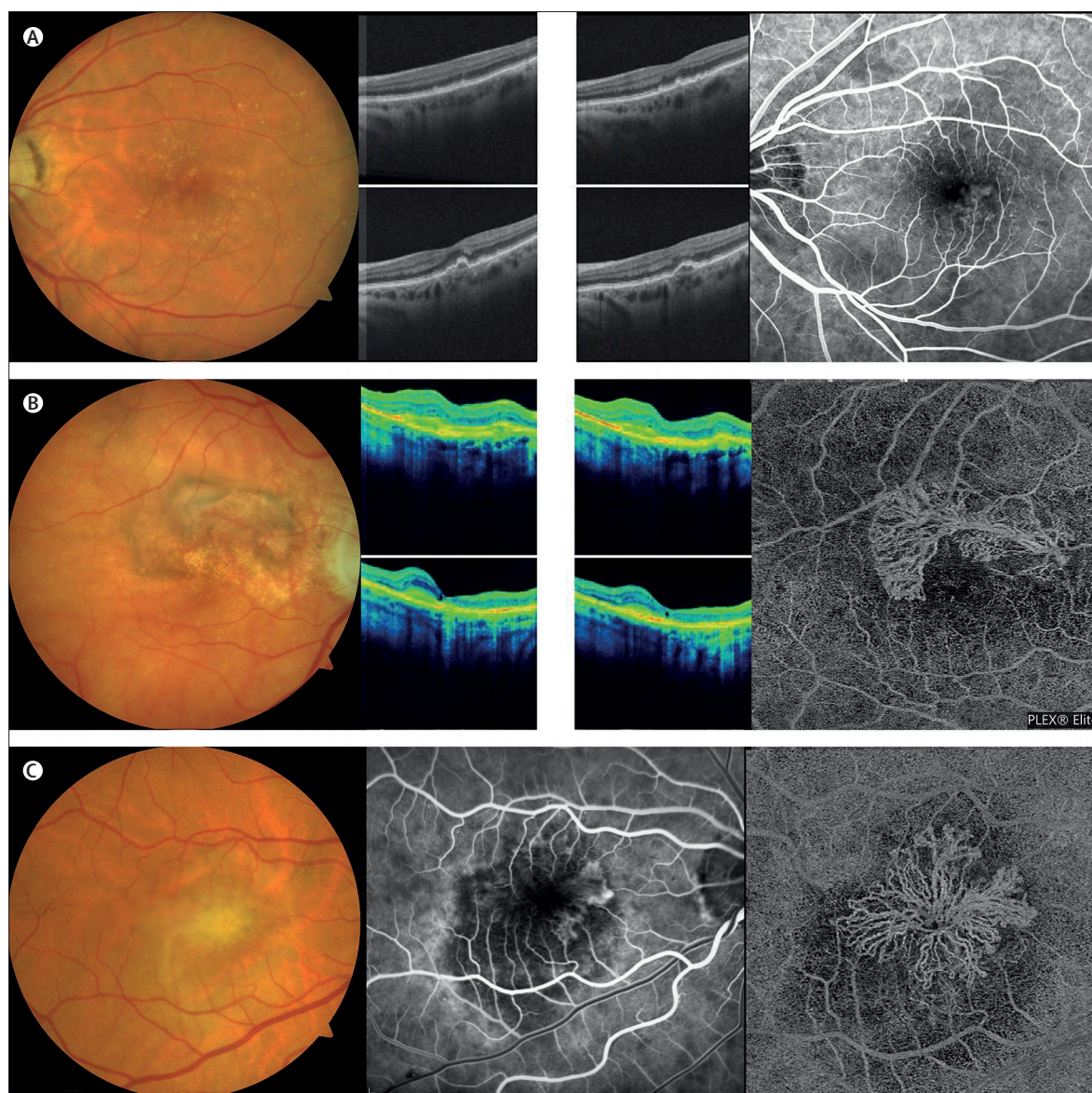

Figure 2: Multimodal imaging of AMD

(A) Large soft drusen on colour photography (left), spectral-domain optical coherence tomography (middle), and fluorescein angiography (right). (B) Recent-onset neovascular AMD on colour photography (left), spectral-domain optical coherence tomography (middle), and optical coherence tomography angiography showing appearance of choroidal new vessels (right). (C) Longer-standing neovascular AMD with fibrous scar on colour photography (left), fluorescein angiography (middle), and optical coherence tomography angiography showing Medusa-like appearance of choroidal new vessels (right). AMD=age-related macular degeneration.

(BDES), and Rotterdam Study (RS)—have provided individual and pooled data on AMD prevalence and incidence in white populations.¹⁰

Many risk factors have been identified for AMD. Age is by far the strongest risk factor, with nearly all late AMD cases occurring in people older than 60 years. The estimated prevalence of late AMD in the three large population-based studies was 0.2% (10 of 4797 participants) for people aged 55–64 years, and increased to 13.1% (68 of 521) for people more than 85 years of age.¹⁸ BMES showed the 15-year incidence was 22.7%

(462 of 2036) for early AMD and 6.8% (165 of 2421) for late AMD.¹⁹ AMD incidence was greater in women than in men for all age groups. Meta-analysed data from 14 population-based cohort studies in the European Eye Epidemiology consortium²⁰ showed that overall prevalence was 13.2% for early AMD and 3.0% for late AMD for people aged 70 years or older. This pattern was similar to those recorded in BDES, in which the 5-year incidence of AMD was 60% lower for each successive generation, as defined by year of birth (1901–24, 1925–45, 1946–64, and 1965–84).²¹

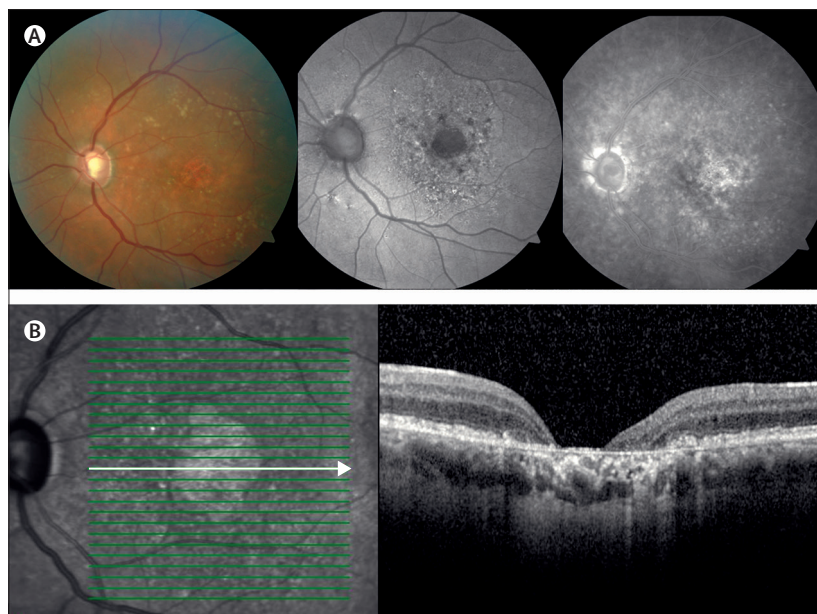

Figure 3: Multimodal imaging of geographic atrophy

(A) Large soft drusen surrounding an area of geographic atrophy on colour fundus photography (left), fundus autofluorescence imaging (middle), and fluorescein angiography (right). (B) Near-infrared imaging (left) and optical coherence tomography (right) of geographic atrophy.

A global meta-analysis³ showed an almost two-times higher prevalence of early and any AMD in European white people compared with Asian people (11.2% vs 6.8% for early AMD; 12.3% vs 7.4% for any AMD). Early, late, and all AMD were also more prevalent in European white than in African people (11.2% vs 7.1% for early AMD; 0.5% vs 0.3% for late AMD; 12.3% vs 7.5% for all AMD), with no differences in prevalence found between Asian and African populations. European white people had a higher prevalence of geographic atrophy (1.11%) than did African (0.14%), Asian (0.21%), and Hispanic people (0.16%). The prevalence of neovascular AMD, however, was similar in all ethnic groups, with a pooled prevalence of 0.46%.³

AMD risk is influenced by non-genetic and environmental factors, such as smoking and diet.²² Smoking is the strongest (and only agreed upon) modifiable risk factor for AMD, and has been consistently associated with a two-times increased risk for developing late AMD (odds ratios 1.8–3.0), and around a 10-year-younger age at onset.^{18,23} Other factors with less robust evidence for their influence on AMD risk include sunlight exposure, iris colour,¹⁸ and alcohol consumption.²⁴ Inflammatory mediators, measured in the form of C-reactive protein and other markers, are elevated in AMD.^{25,26} The possible risks of cataract surgery in eyes with early AMD are uncertain; a Cochrane review²⁷ showed insufficient evidence to support cataract surgery as a risk factor for late AMD.

Cardiovascular disease risk factors, such as hypertension and hyperlipidaemia, have also been inconsistently

associated with AMD risk.²⁸ Elevated serum lipids were associated with increased risk of intermediate AMD in some studies²⁹ but not in others.³⁰

Implications of AMD

AMD has widespread effects on quality of life. Studies show that patients with AMD report greater life stress, lower satisfaction, lower activity levels, and increased depression than do similarly aged people without AMD.³¹ When treatment outcomes do not meet expectations, depression is prevalent, even among patients who have received anti-VEGF treatment.³² Reported health-related quality of life was similar or lower in patients with AMD than in those with other serious chronic health conditions.³³

AMD has been associated with increased risk of functional disability in older adults.³⁴ BMES showed that, compared with participants with no AMD, participants with AMD (of any stage) had a roughly two-times higher risk of negative effects on activities of daily living.³⁴ AMD is linked to an increased risk of falls and other injuries.³⁵ Several studies suggest a direct association between vision loss in AMD and number of falls.³⁵

AMD increases the risk of cognitive impairment, including Alzheimer's disease.³⁶ Some studies reported that AMD, especially atrophic AMD, is independently associated with cognitive impairment.³⁶ A Taiwanese study found that atrophic AMD was independently associated with an increased risk of subsequent Alzheimer's disease or dementia,³⁷ although this association was not observed in a UK-based study.³⁸ Several studies have investigated whether AMD patients are at increased risk of death, particularly cardiovascular mortality, but findings have been inconsistent.³⁹ A ten-study meta-analysis found that late AMD was associated with a 20% increase in all-cause mortality and a 46% increase in cardiovascular mortality.³⁹

Genetics

AMD is a multifactorial disorder with a strong genetic component.⁴⁰ Discovery of genetic loci associated with AMD was one of the first major successes to come from genome-wide association studies.⁴⁰ Since then, large such studies have been done by international consortia for AMD.^{41,42} By 2017, 52 common and rare variants at 34 genetic loci had been identified to be independently associated with late AMD on the basis of 16 144 cases of late AMD and 17 832 controls.⁴³

The presence of very rare coding variants (frequency <0.1%) in complement factor H (*CFH*), complement factor I (*CFI*), and TIMP metalloproteinase inhibitor 3 (*TIMP3*) suggests causal roles for these genes in AMD pathogenesis.⁴³ The complement pathway (*CFH*, *CFI*, *C2*, *CFB*, and *C3*) is mainly implicated,⁴⁴ followed by the age-related maculopathy susceptibility 2 (*ARMS2*) locus, which does not yet have an identified gene product.⁴⁵ *TIMP3* encodes a matrix metalloproteinase inhibitor that is involved in regulating the degradation of

the extracellular matrix and is implicated in ageing and Sorsby fundus dystrophy.⁴⁶ Altogether, the 52 variants explained 27·2% of disease variability, and more than half the genomic heritability of AMD.⁴³

Discovery of these genetic variants has led to formulation of genetic risk scores to help predict the risk of developing late AMD. Risk scores that included age, sex, smoking, and early AMD phenotypes had large area under the receiver operating curve values (0·85–0·91).^{47–49} In a study by Buitendijk and colleagues,⁴⁹ the cumulative incidence of late AMD, depending on age alone, peaked at less than 20%; however, with the addition of genetic and environmental risk scores, cumulative risk could be further refined from virtually 0% to more than 65% for those with the highest risk scores (appendix). However, the American Academy of Ophthalmology advises against routine predictive genetic testing for AMD because potential ethical, legal, and societal risks outweigh potential benefits.⁵⁰

Several gene–environment interactions for AMD have been reported. Smoking increases AMD risk for all genotypes of *CFH*, *ARMS2*, and *HTRA* serine peptidase 1 (*HTRA1*).^{2,51,52} In monozygotic twins discordant for AMD signs, twins with more advanced AMD had greater exposure to smoking than twins with less advanced AMD.⁵³

Pathogenesis of AMD

The characteristic lesions of AMD are drusen, which are visible clinically in both the macula and retinal periphery. Colour fundus photography and clinical examination can be used to document drusen according to their size as hard (or small), medium (>63 µm), or large (>125 µm).⁵⁴ Another form, compound drusen, can exist in the retinal periphery, but its implications are unclear.⁵⁵ On histology and electron microscopy, drusen, particularly large drusen, correspond to basal linear deposits that contain membranous material and are located between the basement membrane of the retinal pigment epithelium and the inner collagenous layer of Bruch's membrane.⁵⁶

Drusen consist of various components, including neutral lipids with esterified and unesterified cholesterol (>40% of volume),⁵⁷ more than 129 different proteins⁵⁵—including TIMP3, vitronectin, β-amyloid, apolipoproteins (E, B, A-I, C-I, and C-II), and proteins involved in complement regulation—and zinc and iron ions.⁵⁸

Basal laminar deposits, another type of retinal deposit associated with AMD, are found between the basement membrane of the retinal pigment epithelium and its plasma membrane, and consist of basement membrane proteins and long-spacing collagen.^{55,59} These two types of deposit might reflect different retinal pigment epithelium responses to cellular stress, resulting in the major manifestations of early AMD lesions: drusen and retinal pigmentary abnormalities.⁵⁹

Regarding neovascular AMD, subtypes of choroidal neovascularisation are classified according to the site of

suspected invasion into the retina.⁶⁰ Type 1 neovascularisation arises when choroidal neovascularisation proliferation occurs below the retinal pigment epithelium, and corresponds to an occult choroidal neovascularisation with a poorly defined pattern of leakage on fluorescein angiography. Type 2 neovascularisation refers to choroidal neovascularisation proliferation above the retinal pigment epithelium in the subretinal space, and corresponds to classic choroidal neovascularisation with intense fluorescein leakage. Type 3 neovascularisation (or retinal angiomatous proliferation) occurs when the retinal circulation is involved, with an anastomosis between the choroidal and retinal circulations.^{61–63} A further subclassification of type 1 choroidal neovascularisation known as polypoidal choroidal vasculopathy, which has a large aneurysmal component, is observed more commonly in African and Asian people,^{3,64} with a reported frequency of 22% to 62% among people with AMD in Asian populations (two-times to four-times higher than that in European populations [8–13%]).⁶⁴

Geographic atrophy, another late manifestation of AMD, is characterised by loss of retinal pigment epithelial cells, overlying photoreceptors, and underlying choroidal capillaries.⁶⁵ Histological studies suggest that, in geographic atrophy, atrophy of the retinal pigment epithelium takes place first, followed by degeneration of the choriocapillaris.⁶⁵

Prevention and delay of AMD progression

In the AREDS⁶⁶ large multicentre clinical trial, treatment with a combined supplement containing high doses of zinc and antioxidants (ascorbic acid [vitamin C], vitamin E, β carotene, and copper) reduced the risk of progression to advanced AMD by around 25% (odds ratio 0·72, 95% CI 0·52–0·98) after an average 6·3-year follow-up. In the follow-up study (AREDS2),^{51,67} in which the carotenoids lutein and zeaxanthin were added to the AREDS formula, people in the lowest quintile in terms of dietary lutein and zeaxanthin intake benefited most from the addition of these carotenoids, with around 10% reduced risk of progression to advanced AMD. Furthermore, when β carotene was replaced with lutein, the incremental benefit increased to 18%, probably because of reduced competitive carotenoid absorption. Therefore, lutein and zeaxanthin were considered a better addition to the AREDS supplement than β carotene, also allowing the potential increased risk of lung cancer from β carotene in past smokers to be avoided.⁵¹ A large meta-analysis⁶⁸ also showed that high dietary intake of lutein and zeaxanthin was useful in reducing late AMD risk.

BMES⁶⁹ provided evidence of a protective role for fish and ω-3 fatty acids. Evidence of a linear association between increasing fish consumption and reduced AMD risk was also shown in a meta-analysis.⁷⁰ By contrast, AREDS2⁷¹ showed no net benefit of ω-3 fatty acid supplementation, and a systematic review⁷² concluded no

Treatment	Control	Follow-up duration (years)	Mean change in visual acuity (ETDRS test letters)		
			Treatment group	Control group	
Neovascular AMD					
Macugen ⁷⁴	Pegaptanib 1 mg every 6 weeks	Sham injection every 6 weeks	1	37% maintained or gained ≥0 letters	23% maintained or gained ≥0 letters
MARINA ⁷⁵	Ranibizumab 0.5 mg monthly	Sham injection monthly	1	+7.2	-10.4
ANCHOR ⁷⁶	Ranibizumab 0.5 mg monthly plus sham photodynamic therapy	Sham injection monthly plus verteporfin photodynamic therapy	1	+11.3	-9.5
VIEW 1 ⁷⁷	Aflibercept 2 mg every 2 months	Ranibizumab 0.5 mg monthly	1	+7.9	+8.1
VIEW 2 ⁷⁷	Aflibercept 2 mg every 2 months	Ranibizumab 0.5 mg monthly	1	+8.9	+9.4
CATT ⁷⁸	Bevacizumab 1.25 mg monthly	Ranibizumab 0.5 mg monthly	1	+7.8	+8.8
IVAN ⁷⁹	Bevacizumab 1.25 mg monthly	Ranibizumab 0.5 mg monthly	2	+4.1	+4.9
GEFAL ⁸⁰	Bevacizumab 0.5 mg monthly for 3 months, then as required	Ranibizumab 0.5 mg monthly for 3 months, then as required	1	+4.8	+2.9
BRAMD ⁸¹	Bevacizumab 1.25 mg monthly	Ranibizumab 0.5 mg monthly	1	+5.1	+6.4
HARBOR ⁸²	Ranibizumab 0.5 mg monthly for 3 months, then as required	Ranibizumab 0.5 mg monthly	2	+7.9	+9.1
TREX ⁸³	Ranibizumab 0.5 mg monthly for at least 3 months until disease is inactive, then extension per protocol	Ranibizumab 0.5 mg monthly	1	+10.5	+9.2
LUCAS ⁸⁴	Bevacizumab 1.25 mg monthly until disease is inactive, then extension by 2 weeks up to a maximum of 12 weeks	Ranibizumab 0.5 mg monthly until inactive, then extension by 2 weeks up to a maximum of 12 weeks	1	+7.9	+8.2
AURORA ⁸⁵	Conbercept 2 mg monthly for 3 months, then monthly or as required	Conbercept 0.5 mg monthly for 3 months, then monthly or as required	1	+15.4	+9.3
OPH1002 ⁸⁶	Pegpleranib 1.5 mg plus ranibizumab 0.5 mg monthly	Ranibizumab 0.5 mg monthly	1	+10.7	+9.8
OPH1003 ⁸⁶	Pegpleranib 1.5 mg plus ranibizumab 0.5 mg monthly	Ranibizumab 0.5 mg monthly	1	+9.9	+10.4
HAWK ⁸⁷	Brolucizumab 6 mg monthly for 3 months, then every 2 or 3 months as required	Aflibercept 2 mg monthly for 3 months, then every 2 months	1	Non-inferiority endpoint reached	Not published
HARRIER ⁸⁷	Brolucizumab 6 mg monthly for 3 months, then every 2 or 3 months as required	Aflibercept 2 mg monthly for 3 months, then every 2 months	1	Non-inferiority endpoint reached	Not published
Pazopanib ⁸⁸	Pazopanib 10 mg/mL topical eye drops 2–4 times a day plus ranibizumab as required	Ranibizumab 0.5 mg monthly	1	+0.3 to +1.8	+1.4
Atrophic AMD					
MAHALO ⁸⁹	Lampalizumab 10 mg monthly	Sham injection monthly	1	20% reduction in GA growth; 44% reduction in those with CFI risk allele; -3.3 letters	-4.9 letters
GATE ⁹⁰	Tandospirone 1.75% topical ocular drop twice daily	Vehicle topical eye drops twice daily	30 months	1.76-mm ² growth in GA	1.76-mm ² growth in GA
COMPLETE ⁹¹	Eculizumab 900 mg intravenous infusion weekly for 4 weeks, followed by 1200 mg every 2 weeks until week 24	Normal saline intravenous infusion weekly for 4 weeks, followed by 1200 mg every 2 weeks until week 24	1 year	+0.37-mm growth in mean square root of GA	+0.37-mm growth in mean square root of GA
AMD=age-related macular degeneration. ETDRS=Early Treatment Diabetic Retinopathy Study. GA=geographic atrophy. CFI=complement factor I.					
Table 2: Outcomes of major treatment trials of late AMD					

AMD=age-related macular degeneration. ETDRS=Early Treatment Diabetic Retinopathy Study. GA=geographic atrophy. CFI=complement factor I.

Table 2: Outcomes of major treatment trials of late AMD

benefit of increasing dietary ω -3 fatty acids in terms of preventing or slowing AMD progression.

Treatment of neovascular AMD

Anti-VEGF agents

Effective treatment for neovascular AMD is based on inhibition of the angiogenic protein VEGF, which is produced in the retina and induced by hypoxia and other conditions. VEGF increases retinal vascular permeability and promotes neovascularisation.⁷³ The first anti-VEGF

drug to be used in trials for neovascular AMD was pegaptanib sodium, an aptamer that binds VEGF₁₆₅ and larger isoforms⁷⁴ (table 2). Ranibizumab is an antibody fragment that also binds all VEGFA isoforms, and was used in the key phase III trials MARINA⁷⁵ (for occult choroidal neovascularisation; compared with sham injections) and ANCHOR⁷⁶ (for classic choroidal neovascularisation; compared with verteporfin photodynamic therapy) that led to widespread use of ranibizumab for treatment of neovascular AMD (table 2).

Bevacizumab, which binds all isoforms of VEGFA and is approved for the treatment of metastatic colon cancer, was initially introduced as intravenous therapy for AMD,⁹² and subsequently used off-label as an intravitreal injection.⁹³

The Comparison of Age-Related Macular Degeneration Treatment Trials (CATT)⁷⁸ in the USA compared ranibizumab and bevacizumab for the treatment of neovascular AMD, and showed similar visual acuity outcomes for the two drugs. The Inhibition of VEGF in Age-Related Choroidal Neovascularisation (IVAN) trial⁷⁹ in the UK showed similar outcomes to CATT, which were also confirmed in subsequent trials^{80,81,84} (table 2) and a Cochrane systematic review.⁹⁴ Clinicians worldwide continue to treat AMD with off-label bevacizumab, which is a small fraction of the cost of ranibizumab and appears to have equivalent effectiveness.

Aflibercept is a recombinant protein that includes binding domains of VEGF receptors 1 and 2, and is the most recent major new molecule to be used clinically worldwide. Aflibercept blocks all VEGFA isoforms and VEGFB, and blocks placental growth factor (although the potential benefit of this blockade is still unclear). The VEGF Trap-Eye: Investigation of Efficacy and Safety in Wet AMD (VIEW) trials⁷⁷ showed that intravitreal aflibercept, given 2-monthly after loading, was non-inferior to monthly ranibizumab for both visual acuity gains and fluid resolution (table 2). In different optical coherence tomography compartments (intraretinal, subretinal, sub-retinal pigment epithelium), 4-weekly aflibercept achieved fluid resolution in a slightly higher proportion of patients than 8-weekly aflibercept by 1 year.⁹⁵ This finding matches the clinical observation that most (but not all) patients managed with aflibercept can be extended to 2-monthly injections.

Dosing regimens

The best maintenance regimen to use after initial loading phases of anti-VEGF therapy has been debated. Although the early MARINA⁷⁵ and ANCHOR⁷⁶ trials suggested that monthly anti-VEGF treatment was necessary to maintain vision, the CATT⁷⁸ and IVAN⁷⁹ studies showed that monthly treatment was associated with only slightly better outcomes than aggressive as-required regimens that necessitated seven to eight injections in the first year. Later trials of ranibizumab established optimum outcomes for as-required regimens, with gains of 7·9 letters at 2 years from an average 13·3 injections⁸² (table 2). This study also showed that, although most patients had a good response by 3 months, around one in eight patients were late responders.⁹⁶

Besides monthly and as-required approaches, treat-and-extend regimens, which merge scheduled treatment with flexibility of treatment intervals based on both visual and anatomic outcomes, have been popularised (table 2), and have now become standard for anti-VEGF therapy in neovascular AMD in many countries, including the

USA and Australia.^{83,97} The Lucentis Compared to Avastin Study (LUCAS)⁹⁸ used a treat-and-extend regimen, reporting good 2-year outcomes with use of eight to nine injections per year (table 2). Treat-and-extend regimens⁹⁹ are beginning to replace the as-required regimens typically used in the UK⁹⁷ and elsewhere, following reports of poor long-term outcomes from as-required regimens in different countries.¹⁰⁰ In long-term follow-up of 65 patients from pivotal neovascular AMD trials, visual acuity in 24 patients (37%) was reduced to 6/60 or worse by 7 years.¹⁰¹ In the CATT study,¹⁰² after 5 years, this proportion was 20%, and mean visual acuity had fallen to three letters lower than at baseline.

In a UK-based multicentre study of around 93 000 injections for neovascular AMD in 11 000 patients,^{100,103} after 2 years of as-required treatment, visual acuity had increased to 56 letters (baseline 55 letters, Snellen equivalent acuity of 6/21), and fell to a mean of 53 letters (–2 letters below baseline) by 3 years.¹⁰⁰ Number of ranibizumab injections decreased from a mean of 5·7 in year 1 to 3·7 in years 2 and 3, and baseline visual acuity was a crucial predictor of outcomes.¹⁰⁰ 16% of eyes assessed in the study were second-treated eyes, which typically started treatment with better baseline visual acuity (average 65 letters, Snellen equivalent 6/15, close to driving-standard vision), and maintained better vision than first-treated eyes for at least 3 years.¹⁰³ Second-eye involvement occurred in around 14% of patients per year for fellow eyes with a visual acuity of 6/60 or better at baseline; for eyes with 6/18 or better baseline vision, second-eye involvement was 50% by 3 years. The data also suggest that neovascular AMD should be detected rapidly, when vision is still fairly good, because presenting vision is the strongest predictor of final vision. Undertreatment of fellow eyes with neovascular AMD is a predictor of further vision decline.¹⁰⁴

Population impact

Following the introduction of anti-VEGF therapy, the incidence of AMD-related blindness has fallen dramatically (by around 50%) in Denmark and Scotland.^{105,106} The UK AMD Electronic Medical Record System (EMR) Users Group reported the cumulative incidence of new blindness (worse than 6/60 in the treated eye) in patients receiving as-required anti-VEGF therapy as 5% at 1 year, 9% at 2 years, 12% at 3 years, and 16% at 4 years.¹⁰⁷ These values were substantially lower than those previously reported in a study of the natural history of untreated neovascular AMD,¹⁰⁸ in which over 75% of eyes not blind at baseline developed new blindness within 3 years. The AMD EMR Users Group study¹⁰⁷ also found that the cumulative incidence of new visual impairment was 30% at 1 year, 41% at 2 years, 49% at 3 years, and 54% at 4 years, suggesting considerable scope for improvement in outcomes.

Real-world studies indicate that relative undertreatment of neovascular AMD is very frequent. The AURA

Study¹⁰⁹ of 2227 patients estimated that at least 5.1 ranibizumab injections were needed to maintain visual acuity from baseline to year 1, and that 8.3 injections were needed to maintain visual acuity from years 1 to 2. Overall, the mean number of injections given in year 1 was 5.4, but only 4.5 were given in year 2. Thus, the injection number needed to maintain acuity was higher than that typically administered in AURA. Gillies and colleagues¹¹⁰ reported a real-world comparison between ranibizumab and aflibercept in treatment-naïve patients with neovascular AMD, with similar baseline characteristics and relatively good starting vision (n=197 eyes per treatment group). The mean numbers of injections (8.1 for ranibizumab and 8.0 for aflibercept) and visits to the clinic (9.6 and 9.5) were similar in both groups, as were 1-year gains (+3.7 letters and +4.3 letters).

Treatments for subtypes of neovascular AMD

The seminal anti-VEGF trials for AMD were done in patients with occult (MARINA)⁷⁵ and classic (ANCHOR)⁷⁶ choroidal neovascularisation lesions. Although anti-VEGF therapy is clearly effective for choroidal neovascularisation, there is less strong evidence for its efficacy in other subtypes of AMD, such as polypoidal choroidal vasculopathy⁶⁴ and retinal angiomatous proliferation.⁶²

The 12-month findings from trials of therapy for polypoidal choroidal vasculopathy might clarify these issues. The EVEREST I¹¹¹ and II¹¹² trials compared ranibizumab monotherapy with ranibizumab combined with verteporfin photodynamic therapy, and found similar visual acuity outcomes, but better anatomical outcomes in terms of a higher proportion of eyes with complete regression of polyps (combination therapy 78% [14 of 18 patients] vs monotherapy 29% [6 of 21]) and fluid-free retina in patients who received the combination therapy. By contrast, the PLANET study¹¹³ found that aflibercept monotherapy was non-inferior to aflibercept combined with rescue photodynamic therapy in terms of vision gained (+10.7 letters for monotherapy and +10.8 letters for combination therapy at 12 months) and inactive polyps (81.7% [116 participants] and 88.9% [136]). The PLANET study¹¹⁴ also showed improvements in visual (+10.7 letters) or functional outcomes in more than 85% of participants who were treated with intravitreal aflibercept injection monotherapy, with no signs of leakage from polypoidal lesions in more than 80%. The addition of photodynamic therapy to intravitreal aflibercept injection did not confer additional benefits in visual outcomes; however, as only a few participants met the criteria of a suboptimal response to receive photodynamic therapy, the benefit of adding photodynamic therapy for polypoidal choroidal vasculopathy cannot be established from this trial.¹¹⁴

Safety

The systemic and ocular safety of anti-VEGF agents has been much investigated. For ranibizumab, which has

been trialled more than other agents, a 2014 systematic review and meta-analysis of randomised trials found no relationship with mortality, but a possible relationship between more intensive treatment and risk of systemic vascular events.¹¹⁵ A US Medicare beneficiary data linkage study reported no increased risk of acute myocardial infarction, stroke, or all-cause mortality from ranibizumab use.¹¹⁶ In terms of ocular safety, post-injection infection (endophthalmitis) was rare (1 per 1700 injections), occurring in 11 (<1%) of 1185 patients in the CATT study.¹¹⁷

Treatment of atrophic AMD

Atrophic AMD (geographic atrophy) is estimated to account for 20% of legal blindness (20/200 [Snellen equivalent 6/60] or worse in the better eye) in the USA.¹¹⁸ When affecting the foveal centre, geographic atrophy typically impairs driving vision as well as the ability to read and to recognise faces. However, visual acuity does not correlate well with the extent of geographic atrophy because the fovea can be spared or surrounded for extended periods.¹³ Therefore, use of traditional visual acuity as an endpoint in clinical trials can be problematic, as the study duration could be prohibitively long because of the relatively slow growth of geographic atrophy lesions, particularly in the early stages. Alternative clinical endpoints are being explored, including improved reading indices,¹¹⁹ geographic atrophy growth defined by fundus autofluorescence imaging, optical coherence tomography indices, and composite endpoints based on multimodal imaging.¹²⁰

Complement inhibition has been identified as an important potential therapeutic intervention for atrophic AMD.¹²¹ Drugs targeting the complement pathway, such as eculizumab⁹¹ and lampalizumab,⁸⁹ have been tested in phase 2 and phase 3 clinical trials (table 2). In the MAHALO phase II trial,⁸⁹ compared with a sham control, lampalizumab treatment led to a 20% reduction in geographic atrophy area progression, and a greater reduction of 44% in *CFI* risk-allele carriers (around half the trial sample). However, findings from the phase III trials Chroma and Spectri¹²² showed that lampalizumab did not reduce geographic atrophy enlargement compared with a sham control during 48 weeks of treatment. Furthermore, in the COMPLETE study,⁹¹ eculizumab showed no effect on geographic atrophy growth.

Other agents such as tandospirone eye drops⁹⁰ did not affect the progression of geographic atrophy (table 2). Tandospirone is a partial agonist of the serotonin (5-hydroxytryptamine) 1A receptor, a mechanism considered potentially neuroprotective in CNS injury similar to that seen in geographic atrophy.

Alternative anti-VEGF therapies

The results of trials of newer anti-VEGF therapies, including intravitreal therapy with conbercept⁸⁵ or brolucizumab,^{87,123,124} have been reported for neovascular

AMD (table 2). The phase II trial⁸⁵ of conbercept suggested similar or greater visual acuity gains and similar injection frequency to that of ranibizumab in the CATT study. Brolucizumab was non-inferior to ranibizumab in phase II trials, and showed a 1-month increase in the median time to post-baseline therapy, suggesting potentially longer treatment intervals than those of ranibizumab.¹²³ Brolucizumab also showed greater fluid resolution than aflibercept.⁸⁷

Strittmatter and colleagues¹²⁵ postulated that targeting platelet-derived growth factor receptors and VEGF receptors together could inhibit development of pericyte scaffolds, thus better attenuating choroidal neovascularisation. A trial series investigated whether this dual antagonism could improve neovascular AMD outcomes compared with anti-VEGF monotherapy.⁸⁸ Phase IIb trials of the platelet-derived growth factor antagonist pegpleranib¹²⁶ showed a 62% greater incremental benefit of combination therapy (pegpleranib and ranibizumab) compared with anti-VEGF monotherapy (ranibizumab alone).¹²⁷ However, two phase III trials^{86,128} showed no visual or anatomical benefit of combination therapy compared with ranibizumab monotherapy (table 2).

Future directions

Practical therapeutic strategies for a complex disease such as AMD are likely to combine multiple factors, including diet, lifestyle, and improved pharmacological interventions, taking into account personalised genetic information.¹²⁹ There is increasing interest in interventions to delay the progression from early to late stages of AMD. One area of research is high-dose statin therapy, shown in some small studies to be associated with drusen regression.^{130,131} Given the high lipid content of drusen, there is a reasonable biological plausibility for such a mechanism of action, and well-established treatments such as statins could easily be translated into clinical practice. However, evidence remains mixed, with a Cochrane review finding no benefit of statin use in delaying AMD progression.¹³²

Gene therapies involving expression of anti-angiogenic proteins by gene delivery have been proposed for neovascular AMD to reduce intravitreal therapy, with preclinical trials done in animal models;¹³³ the proposed modes of administration are clinic-based intravitreal injection or operating theatre-based subretinal injections. Early data from in-human studies of chronic neovascular AMD suggested safety and early efficacy of subretinal injection of rAAV.sFLT-1, a recombinant adeno-associated viral vector encoding soluble VEGF receptor 1.^{134,135} Stem-cell-based therapies, particularly for advanced atrophic AMD to potentially replace dead or dysfunctional retinal pigment epithelium with healthy retinal pigment epithelium, are currently being explored.^{133,136}

Visual rehabilitation with low-vision magnifiers, including hand or stand magnifiers, spectacles, and

closed circuit television, has been the principal method for helping patients with late AMD. Although these tools can be effective for correcting overall visual functioning, they are cumbersome to use and cosmetically burdensome.¹³⁷ Therefore, intraocular implants have become a potentially attractive alternative to extraocular visual aids. A 2017 review of seven types of intraocular lenses recommended for AMD patients found no single ideal lens for use in existing AMD that did not have considerable drawbacks.¹³⁷ Further independent clinical studies with long follow-up are necessary before general use of these optical devices by people with AMD.

Advances in electronic technology have made artificial vision through use of retinal prostheses feasible. Two commercial devices have been tested in multiple human clinical trials: the Argus II electronic epiretinal device (Second Sight Medical Products, CA, USA) and the Alpha-IMS electronic subretinal device (Retina Implant AG, Germany).^{138,139} These devices were originally designed for patients with advanced retinitis pigmentosa, a form of inherited retinal degeneration that is generally much more severe than AMD. The prostheses provide discrimination between light and dark and, in some patients, recognition of large objects and improved visual function. The cost and longevity of these prostheses limit their use in clinical practice at present.

Conclusion

Over the past decade, major advances have been made in our understanding of the genetic basis of AMD, imaging of the pathological changes that occur, prevention of AMD progression through changes to nutrient intakes, and new therapeutic options in the form of anti-VEGF agents to treat neovascular AMD. As a result, legal blindness and visual impairment from AMD have substantially decreased in incidence. Current research is focused on developing new and longer-lasting agents for neovascular AMD and interventions to slow the progression of geographic atrophy.

Contributors

All authors contributed to the writing of the manuscript and designing of tables and figures.

Declaration of interests

PM has consulted for Novartis, Bayer, Roche, and Abbott. GL has received a travel grant for conference attendance from Bayer. BG declares no competing interests. TYW has consulted for Abbott, Bayer, Boehringer Ingelheim, Genentech, Novartis, Roche, and Santen.

Acknowledgments

This work was supported by the Australian National Health & Medical Research Council (Canberra, Australia).

References

- 1 Coleman HR, Chan CC, Ferris FL 3rd, Chew EY. Age-related macular degeneration. *Lancet* 2008; **372**: 1835–45.
- 2 Lim LS, Mitchell P, Seddon JM, Holz FG, Wong TY. Age-related macular degeneration. *Lancet* 2012; **379**: 1728–38.
- 3 Wong WL, Su X, Li X, et al. Global prevalence of age-related macular degeneration and disease burden projection for 2020 and 2040: a systematic review and meta-analysis. *Lancet Glob Health* 2014; **2**: e106–16.

- 4 Bourne RR, Stevens GA, White RA, et al. Causes of vision loss worldwide, 1990–2010: a systematic analysis. *Lancet Glob Health* 2013; 1: e339–49.
- 5 Cicinelli MV, Rabiolo A, Sacconi R, et al. Optical coherence tomography angiography in dry age-related macular degeneration. *Surv Ophthalmol* 2018; 63: 236–44.
- 6 Sambhav K, Grover S, Chalam KV. The application of optical coherence tomography angiography in retinal diseases. *Surv Ophthalmol* 2017; 62: 838–66.
- 7 Schmidt-Erfurth U, Klmscha S, Waldstein SM, Bogunović H. A view of the current and future role of optical coherence tomography in the management of age-related macular degeneration. *Eye (Lond)* 2017; 31: 26–44.
- 8 Bird AC, Bressler NM, Bressler SB, et al. An international classification and grading system for age-related maculopathy and age-related macular degeneration. *Surv Ophthalmol* 1995; 39: 367–74.
- 9 Ferris FL 3rd, Wilkinson CP, Bird A, et al. Clinical classification of age-related macular degeneration. *Ophthalmology* 2013; 120: 844–51.
- 10 Klein R, Meuer SM, Myers CE, et al. Harmonizing the classification of age-related macular degeneration in the three-continent AMD consortium. *Ophthalmic Epidemiol* 2014; 21: 14–23.
- 11 Davis MD, Gangnon RE, Lee LY, et al. The Age-Related Eye Disease Study severity scale for age-related macular degeneration: AREDS Report No. 17. *Arch Ophthalmol* 2005; 123: 1484–98.
- 12 Ferris FL, Davis MD, Clemons TE, et al. A simplified severity scale for age-related macular degeneration: AREDS Report No. 18. *Arch Ophthalmol* 2005; 123: 1570–74.
- 13 Liew G, Joachim N, Mitchell P, Burlutsky G, Wang JJ. Validating the AREDS Simplified Severity Scale of age-related macular degeneration with 5- and 10-year incident data in a population-based sample. *Ophthalmology* 2016; 123: 1874–78.
- 14 Joachim N, Mitchell P, Kifley A, Rochtchina E, Hong T, Wang JJ. Incidence and progression of geographic atrophy: observations from a population-based cohort. *Ophthalmology* 2013; 120: 2042–50.
- 15 Zhou Q, Daniel E, Maguire MG, et al. Pseudodrusen and incidence of late age-related macular degeneration in fellow eyes in the comparison of age-related macular degeneration treatments trials. *Ophthalmology* 2016; 123: 1530–40.
- 16 Finger RP, Wu Z, Luu CD, et al. Reticular pseudodrusen: a risk factor for geographic atrophy in fellow eyes of individuals with unilateral choroidal neovascularization. *Ophthalmology* 2014; 121: 1252–56.
- 17 Khan KN, Mahroo OA, Khan RS, et al. Differentiating drusen: drusen and drusen-like appearances associated with ageing, age-related macular degeneration, inherited eye disease and other pathological processes. *Prog Retin Eye Res* 2016; 53: 70–106.
- 18 Smith W, Assink J, Klein R, et al. Risk factors for age-related macular degeneration: pooled findings from three continents. *Ophthalmology* 2001; 108: 697–704.
- 19 Joachim N, Mitchell P, Burlutsky G, Kifley A, Wang JJ. The incidence and progression of age-related macular degeneration over 15 years: the Blue Mountains Eye Study. *Ophthalmology* 2015; 122: 2482–89.
- 20 Colijn JM, Buitendijk GHS, Prokofyeva E, et al. Prevalence of age-related macular degeneration in Europe: the past and the future. *Ophthalmology* 2017; 124: 1753–63.
- 21 Cruickshanks KJ, Nondahl DM, Johnson LJ, et al. Generational differences in the 5-year incidence of age-related macular degeneration. *JAMA Ophthalmol* 2017; 135: 1417–23.
- 22 Lambert NG, ElShelmani H, Singh MK, et al. Risk factors and biomarkers of age-related macular degeneration. *Prog Retin Eye Res* 2016; 54: 64–102.
- 23 Mitchell P, Wang JJ, Smith W, Leeder SR. Smoking and the 5-year incidence of age-related maculopathy: the Blue Mountains Eye Study. *Arch Ophthalmol* 2002; 120: 1357–63.
- 24 Adams MK, Chong EW, Williamson E, et al. 20/20—alcohol and age-related macular degeneration: the Melbourne Collaborative Cohort Study. *Am J Epidemiol* 2012; 176: 289–98.
- 25 Shankar A, Mitchell P, Rochtchina E, Tan J, Wang JJ. Association between circulating white blood cell count and long-term incidence of age-related macular degeneration: the Blue Mountains Eye Study. *Am J Epidemiol* 2007; 165: 375–82.
- 26 Kauppinen A, Paterno JJ, Blasiak J, Salminen A, Kaarniranta K. Inflammation and its role in age-related macular degeneration. *Cell Mol Life Sci* 2016; 73: 1765–86.
- 27 Casparis H, Lindsley K, Kuo IC, Sikder S, Bressler NM. Surgery for cataracts in people with age-related macular degeneration. *Cochrane Database Syst Rev* 2017; 2: CD006757.
- 28 Cheung CM, Wong TY. Is age-related macular degeneration a manifestation of systemic disease? New prospects for early intervention and treatment. *J Intern Med* 2014; 276: 140–53.
- 29 Pennington KL, DeAngelis MM. Epidemiology of age-related macular degeneration (AMD): associations with cardiovascular disease phenotypes and lipid factors. *Eye Vis (Lond)* 2016; 3: 34.
- 30 Kabasawa S, Mori K, Horie-Inoue K, et al. Associations of cigarette smoking but not serum fatty acids with age-related macular degeneration in a Japanese population. *Ophthalmology* 2011; 118: 1082–88.
- 31 Brody BL, Gamst AC, Williams RA, et al. Depression, visual acuity, comorbidity, and disability associated with age-related macular degeneration. *Ophthalmology* 2001; 108: 1893–901.
- 32 Casten RJ, Rovner BW. Update on depression and age-related macular degeneration. *Curr Opin Ophthalmol* 2013; 24: 239–43.
- 33 Mitchell J, Bradley C. Quality of life in age-related macular degeneration: a review of the literature. *Health Qual Life Outcomes* 2006; 4: 97.
- 34 Gopinath B, Liew G, Burlutsky G, Mitchell P. Age-related macular degeneration and 5-year incidence of impaired activities of daily living. *Maturitas* 2014; 77: 263–66.
- 35 Wood JM, Lacherez P, Black AA, Cole MH, Boon MY, Kerr GK. Risk of falls, injurious falls, and other injuries resulting from visual impairment among older adults with age-related macular degeneration. *Invest Ophthalmol Vis Sci* 2011; 52: 5088–92.
- 36 Woo SJ, Park KH, Ahn J, et al. Cognitive impairment in age-related macular degeneration and geographic atrophy. *Ophthalmology* 2012; 119: 2094–101.
- 37 Tsai DC, Chen SJ, Huang CC, Yuan MK, Leu HB. Age-related macular degeneration and risk of degenerative dementia among the elderly in Taiwan: a population-based cohort study. *Ophthalmology* 2015; 122: 2327–35.e2.
- 38 Keenan TD, Goldacre R, Goldacre MJ. Associations between age-related macular degeneration, Alzheimer disease, and dementia: record linkage study of hospital admissions. *JAMA Ophthalmol* 2014; 132: 63–68.
- 39 McGuinness MB, Karahalios A, Finger RP, Guymer RH, Simpson JA. Age-related macular degeneration and mortality: a systematic review and meta-analysis. *Ophthalmic Epidemiol* 2017; 24: 141–52.
- 40 Fritsche LG, Fariss RN, Stambolian D, Abecasis GR, Curcio CA, Swaroop A. Age-related macular degeneration: genetics and biology coming together. *Annu Rev Genomics Hum Genet* 2014; 15: 151–71.
- 41 Cipriani V, Leung HT, Plagnol V, et al. Genome-wide association study of age-related macular degeneration identifies associated variants in the TNXB-FKBPL-NOTCH4 region of chromosome 6p21.3. *Hum Mol Genet* 2012; 21: 4138–50.
- 42 Holliday EG, Smith AV, Cornes BK, et al. Insights into the genetic architecture of early stage age-related macular degeneration: a genome-wide association study meta-analysis. *PLoS One* 2013; 8: e53830.
- 43 Fritsche LG, Igl W, Bailey JN, et al. A large genome-wide association study of age-related macular degeneration highlights contributions of rare and common variants. *Nat Genet* 2016; 48: 134–43.
- 44 Whitmore SS, Sohn EH, Chirco KR, et al. Complement activation and choriocapillaris loss in early AMD: implications for pathophysiology and therapy. *Prog Retin Eye Res* 2015; 45: 1–29.
- 45 SanGiovanni JP, Chew EY. Clinical applications of age-related macular degeneration genetics. *Cold Spring Harb Perspect Med* 2014; 4: a017228.
- 46 Gliem M, Müller PL, Mangold E, et al. Sorsby fundus dystrophy: novel mutations, novel phenotypic characteristics, and treatment outcomes. *Invest Ophthalmol Vis Sci* 2015; 56: 2664–76.
- 47 Chiu CJ, Mitchell P, Klein R, et al. A risk score for the prediction of advanced age-related macular degeneration: development and validation in 2 prospective cohorts. *Ophthalmology* 2014; 121: 1421–27.
- 48 Seddon JM, Reynolds R, Yu Y, Daly MJ, Rosner B. Risk models for progression to advanced age-related macular degeneration using demographic, environmental, genetic, and ocular factors. *Ophthalmology* 2011; 118: 2203–11.

- 49 Buitendijk GH, Ročtchina E, Myers C, et al. Prediction of age-related macular degeneration in the general population: the Three Continent AMD Consortium. *Ophthalmology* 2013; **120**: 2644–55.
- 50 American Academy of Ophthalmology. Age-related macular degeneration PPP—updated 2015. <https://www.aao.org/preferred-practice-pattern/age-related-macular-degeneration-ppp-2015> (accessed Sept 16, 2018).
- 51 Age-Related Eye Disease Study 2 Research Group. Lutein + zeaxanthin and omega-3 fatty acids for age-related macular degeneration: the Age-Related Eye Disease Study 2 (AREDS2) randomized clinical trial. *JAMA* 2013; **309**: 2005–15.
- 52 Seddon JM, Francis PJ, George S, Schultz DW, Rosner B, Klein ML. Association of CFH Y402H and LOC387715 A69S with progression of age-related macular degeneration. *JAMA* 2007; **297**: 1793–800.
- 53 Seddon JM, Reynolds R, Shah HR, Rosner B. Smoking, dietary betaine, methionine, and vitamin D in monozygotic twins with discordant macular degeneration: epigenetic implications. *Ophthalmology* 2011; **118**: 1386–94.
- 54 Curcio CA, Messinger JD, Sloan KR, McGwin G, Medeiros NE, Spaide RF. Subretinal drusenoid deposits in non-neovascular age-related macular degeneration: morphology, prevalence, topography, and biogenesis model. *Retina* 2013; **33**: 265–76.
- 55 Rudolf M, Clark ME, Chimento MF, Li CM, Medeiros NE, Curcio CA. Prevalence and morphology of druse types in the macula and periphery of eyes with age-related maculopathy. *Invest Ophthalmol Vis Sci* 2008; **49**: 1200–09.
- 56 Green WR. Histopathology of age-related macular degeneration. *Mol Vis* 1999; **5**: 27.
- 57 Li CM, Clark ME, Rudolf M, Curcio CA. Distribution and composition of esterified and unesterified cholesterol in extra-macular drusen. *Exp Eye Res* 2007; **85**: 192–201.
- 58 Curcio CA, Johnson M, Huang JD, Rudolf M. Aging, age-related macular degeneration, and the response-to-retention of apolipoprotein B-containing lipoproteins. *Prog Retin Eye Res* 2009; **28**: 393–422.
- 59 Sarks S, Cherepanoff S, Killingsworth M, Sarks J. Relationship of basal laminar deposit and membranous debris to the clinical presentation of early age-related macular degeneration. *Invest Ophthalmol Vis Sci* 2007; **48**: 968–77.
- 60 Gass JDM. Stereoscopic atlas of macular diseases, 4th edn. St Louis: Mosby, 1998.
- 61 Freund KB, Ho IV, Barbazetto IA, et al. Type 3 neovascularization: the expanded spectrum of retinal angiomatous proliferation. *Retina* 2008; **28**: 201–11.
- 62 Yannuzzi LA, Negrão S, Iida T, et al. Retinal angiomatous proliferation in age-related macular degeneration. *Retina* 2001; **21**: 416–34.
- 63 Tsai ASH, Cheung N, Gan ATL, et al. Retinal angiomatous proliferation. *Surv Ophthalmol* 2017; **62**: 462–92.
- 64 Wong CW, Yanagi Y, Lee WK, et al. Age-related macular degeneration and polypoidal choroidal vasculopathy in Asians. *Prog Retin Eye Res* 2016; **53**: 107–39.
- 65 McLeod DS, Grebe R, Bhutto I, Merges C, Baba T, Luty GA. Relationship between RPE and choriocapillaris in age-related macular degeneration. *Invest Ophthalmol Vis Sci* 2009; **50**: 4982–91.
- 66 Age-Related Eye Disease Study Research Group. A randomized, placebo-controlled, clinical trial of high-dose supplementation with vitamins C and E, beta carotene, and zinc for age-related macular degeneration and vision loss: AREDS report no. 8. *Arch Ophthalmol* 2001; **119**: 1417–36.
- 67 Chew EY, Clemons TE, Sangiovanni JP, et al. Secondary analyses of the effects of lutein/zeaxanthin on age-related macular degeneration progression: AREDS2 report No. 3. *JAMA Ophthalmol* 2014; **132**: 142–49.
- 68 Ma L, Dou HL, Wu YQ, et al. Lutein and zeaxanthin intake and the risk of age-related macular degeneration: a systematic review and meta-analysis. *Br J Nutr* 2012; **107**: 350–59.
- 69 Tan JSL, Wang JJ, Flood V, Ročtchina E, Smith W, Mitchell P. Dietary antioxidants and the long-term incidence of age-related macular degeneration: the Blue Mountains Eye Study. *Ophthalmology* 2008; **115**: 334–41.
- 70 Zhu W, Wu Y, Meng YF, Xing Q, Tao JJ, Lu J. Fish consumption and age-related macular degeneration incidence: a meta-analysis and systematic review of prospective cohort studies. *Nutrients* 2016; **8**: E743.
- 71 Chew EY, Clemons TE, Agrón E, et al. Long-term effects of vitamins C and E, β -carotene, and zinc on age-related macular degeneration: AREDS report no. 35. *Ophthalmology* 2013; **120**: 1604–11.e4.
- 72 Lawrenson JG, Evans JR. Omega 3 fatty acids for preventing or slowing the progression of age-related macular degeneration. *Cochrane Database Syst Rev* 2012; **11**: CD010015.
- 73 Shweiki D, Itin A, Soffer D, Keshet E. Vascular endothelial growth factor induced by hypoxia may mediate hypoxia-initiated angiogenesis. *Nature* 1992; **359**: 843–45.
- 74 Gragoudas ES, Adamis AP, Cunningham ET Jr, Feinsod M, Guyer DR. Pegaptanib for neovascular age-related macular degeneration. *N Engl J Med* 2004; **351**: 2805–16.
- 75 Rosenfeld PJ, Brown DM, Heier JS, et al. Ranibizumab for neovascular age-related macular degeneration. *N Engl J Med* 2006; **355**: 1419–31.
- 76 Brown DM, Kaiser PK, Michels M, et al. Ranibizumab versus verteporfin for neovascular age-related macular degeneration. *N Engl J Med* 2006; **355**: 1432–44.
- 77 Heier JS, Brown DM, Chong V, et al. Intravitreal aflibercept (VEGF trap-eye) in wet age-related macular degeneration. *Ophthalmology* 2012; **119**: 2537–48.
- 78 Martin DF, Maguire MG, Fine SL, et al. Ranibizumab and bevacizumab for treatment of neovascular age-related macular degeneration: two-year results. *Ophthalmology* 2012; **119**: 1388–98.
- 79 Chakravarthy U, Harding SP, Rogers CA, et al. Alternative treatments to inhibit VEGF in age-related choroidal neovascularisation: 2-year findings of the IVAN randomised controlled trial. *Lancet* 2013; **382**: 1258–67.
- 80 Kodjikian L, Souied EH, Mimoun G, et al. Ranibizumab versus bevacizumab for neovascular age-related macular degeneration: results from the GEFAL noninferiority randomized trial. *Ophthalmology* 2013; **120**: 2300–09.
- 81 Schauwvlieghe AM, Dijkman G, Hooymans JM, et al. Comparing the effectiveness of bevacizumab to ranibizumab in patients with exudative age-related macular degeneration. The BRAMD Study. *PLoS One* 2016; **11**: e0153052.
- 82 Ho AC, Busbee BG, Regillo CD, et al. Twenty-four-month efficacy and safety of 0.5 mg or 2.0 mg ranibizumab in patients with subfoveal neovascular age-related macular degeneration. *Ophthalmology* 2014; **121**: 2181–92.
- 83 Wyckoff CC, Croft DE, Brown DM, et al. Prospective trial of treat-and-extend versus monthly dosing for neovascular age-related macular degeneration: TREX-AMD 1-year results. *Ophthalmology* 2015; **122**: 2514–22.
- 84 Berg K, Pedersen TR, Sandvik L, Bragadóttir R. Comparison of ranibizumab and bevacizumab for neovascular age-related macular degeneration according to LUCAS treat-and-extend protocol. *Ophthalmology* 2015; **122**: 146–52.
- 85 Li X, Xu G, Wang Y, et al. Safety and efficacy of conbercept in neovascular age-related macular degeneration: results from a 12-month randomized phase 2 study: AURORA study. *Ophthalmology* 2014; **121**: 1740–47.
- 86 Novartis provides update on pegpleranib Phase III clinical trial program in patients with neovascular age-related macular degeneration (nAMD or wet AMD). Dec 12, 2016. <https://www.novartis.com/news/media-releases/novartis-provides-update-pegpleranib-phase-iii-clinical-trial-program-patients> (accessed Sept 16, 2018).
- 87 Dugel PU, Jaffe GJ, Sallstig P, et al. Brolucizumab versus aflibercept in participants with neovascular age-related macular degeneration: a randomized trial. *Ophthalmology* 2017; **124**: 1296–304.
- 88 Csaky KG, Dugel PU, Pierce AJ, et al. Clinical evaluation of pazopanib eye drops versus ranibizumab intravitreal injections in subjects with neovascular age-related macular degeneration. *Ophthalmology* 2015; **122**: 579–88.
- 89 Yaspan BL, Williams DF, Holz FG, et al. Targeting factor D of the alternative complement pathway reduces geographic atrophy progression secondary to age-related macular degeneration. *Sci Transl Med* 2017; **9**: eaaf1443.

- 90 Jaffe GJ, Schmitz-Valckenberg S, Boyer D, et al. Randomized trial to evaluate tamsulosin in geographic atrophy secondary to age-related macular degeneration: the GATE study. *Am J Ophthalmol* 2015; **160**: 1226–34.
- 91 Yehoshua Z, de Amorim Garcia Filho CA, Nunes RP, et al. Systemic complement inhibition with eculizumab for geographic atrophy in age-related macular degeneration: the COMPLETE study. *Ophthalmology* 2014; **121**: 693–701.
- 92 Michels S, Rosenfeld PJ, Puliafito CA, Marcus EN, Venkatraman AS. Systemic bevacizumab (Avastin) therapy for neovascular age-related macular degeneration twelve-week results of an uncontrolled open-label clinical study. *Ophthalmology* 2005; **112**: 1035–47.
- 93 Rosenfeld PJ, Moshfeghi AA, Puliafito CA. Optical coherence tomography findings after an intravitreal injection of bevacizumab (avastin) for neovascular age-related macular degeneration. *Ophthalmic Surg Lasers Imaging* 2005; **36**: 331–35.
- 94 Solomon SD, Lindsley KB, Krzystolik MG, Vedula SS, Hawkins BS. Intravitreal bevacizumab versus ranibizumab for treatment of neovascular age-related macular degeneration: findings from a Cochrane systematic review. *Ophthalmology* 2016; **123**: 70–77.e1.
- 95 Waldstein SM, Simader C, Staurengi G, et al. Morphology and visual acuity in aflibercept and ranibizumab therapy for neovascular age-related macular degeneration in the VIEW trials. *Ophthalmology* 2016; **123**: 1521–29.
- 96 Stoller GL, Kokame GT, Dreyer RF, Shapiro H, Tuomi LL. Patterns of early and delayed visual response to ranibizumab treatment for neovascular age-related macular degeneration. *JAMA Ophthalmol* 2016; **134**: 545–53.
- 97 Johnston RL, Carius HJ, Skelly A, Ferreira A, Milnes F, Mitchell P. A retrospective study of ranibizumab treatment regimens for neovascular age-related macular degeneration (nAMD) in Australia and the United Kingdom. *Adv Ther* 2017; **34**: 703–12.
- 98 Berg K, Hadzalic E, Gjertsen I, et al. Ranibizumab or bevacizumab for neovascular age-related macular degeneration according to the Lucentis compared to Avastin study treat-and-extend protocol: two-year results. *Ophthalmology* 2016; **123**: 51–59.
- 99 Arnold JJ, Campain A, Barthelmes D, et al. Two-year outcomes of “treat and extend” intravitreal therapy for neovascular age-related macular degeneration. *Ophthalmology* 2015; **122**: 1212–19.
- 100 Writing Committee for the UK Age-Related Macular Degeneration EMR Users Group. The neovascular age-related macular degeneration database: multicenter study of 92 976 ranibizumab injections: report 1: visual acuity. *Ophthalmology* 2014; **121**: 1092–101.
- 101 Rofagha S, Bhisitkul RB, Boyer DS, Sadda SR, Zhang K. Seven-year outcomes in ranibizumab-treated patients in ANCHOR, MARINA, and HORIZON: a multicenter cohort study (SEVEN-UP). *Ophthalmology* 2013; **120**: 2292–99.
- 102 Maguire MG, Martin DF, Ying GS, et al. Five-year outcomes with anti-vascular endothelial growth factor treatment of neovascular age-related macular degeneration: the comparison of age-related macular degeneration treatments trials. *Ophthalmology* 2016; **123**: 1751–61.
- 103 Zarranz-Ventura J, Liew G, Johnston RL, et al. The neovascular age-related macular degeneration database: report 2: incidence, management, and visual outcomes of second treated eyes. *Ophthalmology* 2014; **121**: 1966–75.
- 104 Bhisitkul RB, Desai SJ, Boyer DS, Sadda SR, Zhang K. Fellow eye comparisons for 7-year outcomes in ranibizumab-treated AMD subjects from ANCHOR, MARINA, and HORIZON (SEVEN-UP Study). *Ophthalmology* 2016; **123**: 1269–77.
- 105 Bloch SB, Larsen M, Munch IC. Incidence of legal blindness from age-related macular degeneration in Denmark: year 2000 to 2010. *Am J Ophthalmol* 2012; **153**: 209–213.e2.
- 106 Borooah S, Jegannathan VS, Ambrecht AM, et al. Long-term visual outcomes of intravitreal ranibizumab treatment for wet age-related macular degeneration and effect on blindness rates in south-east Scotland. *Eye (Lond)* 2015; **29**: 1156–61.
- 107 Johnston RL, Lee AY, Buckle M, et al. UK Age-Related Macular Degeneration Electronic Medical Record System (AMD EMR) Users Group Report IV: incidence of blindness and sight impairment in ranibizumab-treated patients. *Ophthalmology* 2016; **123**: 2386–92.
- 108 Wong TY, Chakravarthy U, Klein R, et al. The natural history and prognosis of neovascular age-related macular degeneration: a systematic review of the literature and meta-analysis. *Ophthalmology* 2008; **115**: 116–26.
- 109 Holz FG, Tadayoni R, Beatty S, et al. Determinants of visual acuity outcomes in eyes with neovascular AMD treated with anti-VEGF agents: an instrumental variable analysis of the AURA study. *Eye (Lond)* 2016; **30**: 1063–71.
- 110 Gillies MC, Nguyen V, Daien V, Arnold JJ, Morlet N, Barthelmes D. Twelve-month outcomes of ranibizumab vs. aflibercept for neovascular age-related macular degeneration: data from an observational study. *Ophthalmology* 2016; **123**: 2545–53.
- 111 Koh A, Lai TYY, Takahashi K, et al. Efficacy and safety of ranibizumab with or without verteporfin photodynamic therapy for polypoidal choroidal vasculopathy: a randomized clinical trial. *JAMA Ophthalmol* 2017; **135**: 1206–13.
- 112 Cheung CMG, Lai TYY, Ruamviboonsuk P, et al. Polypoidal choroidal vasculopathy: definition, pathogenesis, diagnosis, and management. *Ophthalmology* 2018; **125**: 708–24.
- 113 Lee WK, Ogura Y, Iida T, et al. Efficacy and safety of intravitreal aflibercept in polypoidal choroidal vasculopathy: 12-month results of the PLANET study. *Invest Ophthalmol Vis Sci* 2017; **58**: 1199.
- 114 Lee WK, Iida T, Ogura Y, et al. Efficacy and safety of intravitreal aflibercept for polypoidal choroidal vasculopathy in the PLANET study: a randomized clinical trial. *JAMA Ophthalmol* 2018; published online May 2. DOI:10.1001/jamaophthalmol.2018.1804
- 115 Ueta T, Noda Y, Toyama T, Yamaguchi T, Amano S. Systemic vascular safety of ranibizumab for age-related macular degeneration: systematic review and meta-analysis of randomized trials. *Ophthalmology* 2014; **121**: 2193–203.e1–7.
- 116 Yashkin AP, Hahn P, Sloan FA. Introducing anti-vascular endothelial growth factor therapies for AMD did not raise risk of myocardial infarction, stroke, and death. *Ophthalmology* 2016; **123**: 2225–31.
- 117 Meredith TA, McCannel CA, Barr C, et al. Postinjection endophthalmitis in the comparison of age-related macular degeneration treatments trials (CATT). *Ophthalmology* 2015; **122**: 817–21.
- 118 Holz FG, Strauss EC, Schmitz-Valckenberg S, van Lookeren Campagne M. Geographic atrophy: clinical features and potential therapeutic approaches. *Ophthalmology* 2014; **121**: 1079–91.
- 119 Kimel M, Leidy NK, Tschosik E, et al. Functional reading independence (FRI) index: a new patient-reported outcome measure for patients with geographic atrophy. *Invest Ophthalmol Vis Sci* 2016; **57**: 6298–304.
- 120 Schaal KB, Rosenfeld PJ, Gregori G, Yehoshua Z, Feuer WJ. Anatomic clinical trial endpoints for nonexudative age-related macular degeneration. *Ophthalmology* 2016; **123**: 1060–79.
- 121 Boyer DS, Schmidt-Erfurth U, van Lookeren Campagne M, Henry EC, Brittain C. The pathophysiology of geographic atrophy secondary to age-related macular degeneration and the complement pathway as a therapeutic target. *Retina* 2017; **37**: 819–35.
- 122 Holz FG, Sadda SR, Busbee B, et al. Efficacy and safety of lampalizumab for geographic atrophy due to age-related macular degeneration: Chroma and Spectri Phase 3 randomized clinical trials. *JAMA Ophthalmol* 2018; **136**: 666–77.
- 123 Holz FG, Dugel PU, Weissgerber G, et al. Single-chain antibody fragment VEGF inhibitor RTH258 for neovascular age-related macular degeneration: a randomized controlled study. *Ophthalmology* 2016; **123**: 1080–89.
- 124 Novartis RTH258 (brolicizumab) demonstrates robust visual gains in nAMD patients with a majority on a 12-week injection interval. Jun 20, 2017. <https://www.novartis.com/news/media-releases/novartis-rth258-brolicizumab-demonstrates-robust-visual-gains-namd-patients> (accessed Sept 16, 2018).
- 125 Strittmatter K, Pomeroy H, Marnieros AG. Targeting platelet-derived growth factor receptor $\beta(+)$ scaffold formation inhibits choroidal neovascularization. *Am J Pathol* 2016; **186**: 1890–99.
- 126 Jaffe GJ, Elliott D, Wells JA, Prenner JL, Papp A, Patel S. A phase 1 study of intravitreal E10030 in combination with ranibizumab in neovascular age-related macular degeneration. *Ophthalmology* 2016; **123**: 78–85.

- 127 Jaffe GJ, Ciulla TA, Ciardella AP, et al. Dual antagonism of PDGF and VEGF in neovascular age-related macular degeneration: a phase IIb, multicenter, randomized controlled trial. *Ophthalmology* 2017; **124**: 224–34.
- 128 Dunn EN, Hariprasad SM, Sheth VS. An overview of the Fovista and Rinucumab trials and the fate of anti-PDGF medications. *Ophthalmic Surg Lasers Imaging Retina* 2017; **48**: 100–04.
- 129 Ratnapriya R, Chew EY. Age-related macular degeneration—clinical review and genetics update. *Clin Genet* 2013; **84**: 160–66.
- 130 Guymer RH, Baird PN, Varsamidis M, et al. Proof of concept, randomized, placebo-controlled study of the effect of simvastatin on the course of age-related macular degeneration. *PLoS One* 2013; **8**: e83759.
- 131 Miller JW. Beyond VEGF—the Weisenfeld lecture. *Invest Ophthalmol Vis Sci* 2016; **57**: 6911–18.
- 132 Gehlbach P, Li T, Hatef E. Statins for age-related macular degeneration. *Cochrane Database Syst Rev* 2015: CD006927.
- 133 MacLaren RE, Bennett J, Schwartz SD. Gene therapy and stem cell transplantation in retinal disease: the new frontier. *Ophthalmology* 2016; **123**: S98–106.
- 134 Constable IJ, Lai CM, Magno AL, et al. Gene therapy in neovascular age-related macular degeneration: three-year follow-up of a phase 1 randomized dose escalation trial. *Am J Ophthalmol* 2017; **177**: 150–58.
- 135 Rakoczy EP, Lai CM, Magno AL, et al. Gene therapy with recombinant adeno-associated vectors for neovascular age-related macular degeneration: 1 year follow-up of a phase 1 randomised clinical trial. *Lancet* 2015; **386**: 2395–403.
- 136 Nazari H, Zhang L, Zhu D, et al. Stem cell based therapies for age-related macular degeneration: the promises and the challenges. *Prog Retin Eye Res* 2015; **48**: 1–39.
- 137 Grzybowski A, Wasinska-Borowiec W, Alio JL, Amat-Peral P, Tabernero J. Intraocular lenses in age-related macular degeneration. *Graefes Arch Klin Exp Ophthalmol* 2017; **255**: 1687–96.
- 138 da Cruz L, Dorn JD, Humayun MS, et al. Five-year safety and performance results from the Argus II retinal prosthesis system clinical trial. *Ophthalmology* 2016; **123**: 2248–54.
- 139 Stingl K, Schippert R, Bartz-Schmidt KU, et al. Interim results of a multicenter trial with the new electronic subretinal implant Alpha AMS in 15 patients blind from inherited retinal degenerations. *Front Neurosci* 2017; **11**: 445.

© 2018 Elsevier Ltd. All rights reserved.